The dentition depicted
cattle less than 30 months of age.

Full set of 8 temporary teeth,
at about 15 months of age



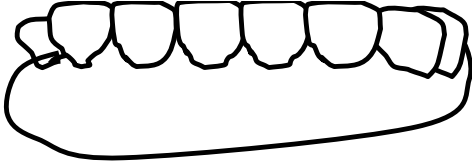

Erupting first set of permanent incisor.



Erupted first set of permanent incisor.



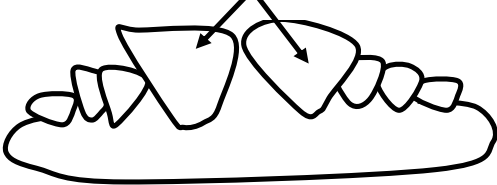

Temporary incisors



Erupting third permanent incisor, top
of tooth **NOT** above gum line,
animal less than 30 months of age.

The dentition depicted
cattle 30 months of age or older

First set permanent incisors

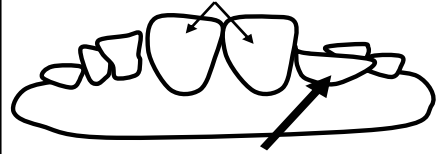

Erupted third permanent incisor, top
of tooth above gum line, animal 30
months of age.

Erupting fourth permanent incisor.



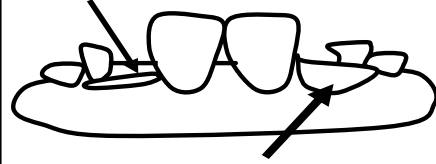

Erupted third permanent incisor
(with top corners of the tooth above
the gum line), animal 30 months of
age or older.



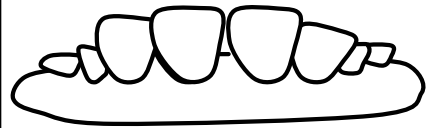

Four permanent incisor, (with
top corners of the second set
above the gum line), animal 30
months of age or older.

Full set of permanent incisors,
animal over 48 months of age.

